

Supplementary Figure S5. Immediate postoperative radiographs of the case in which a catastrophic complication occurred.



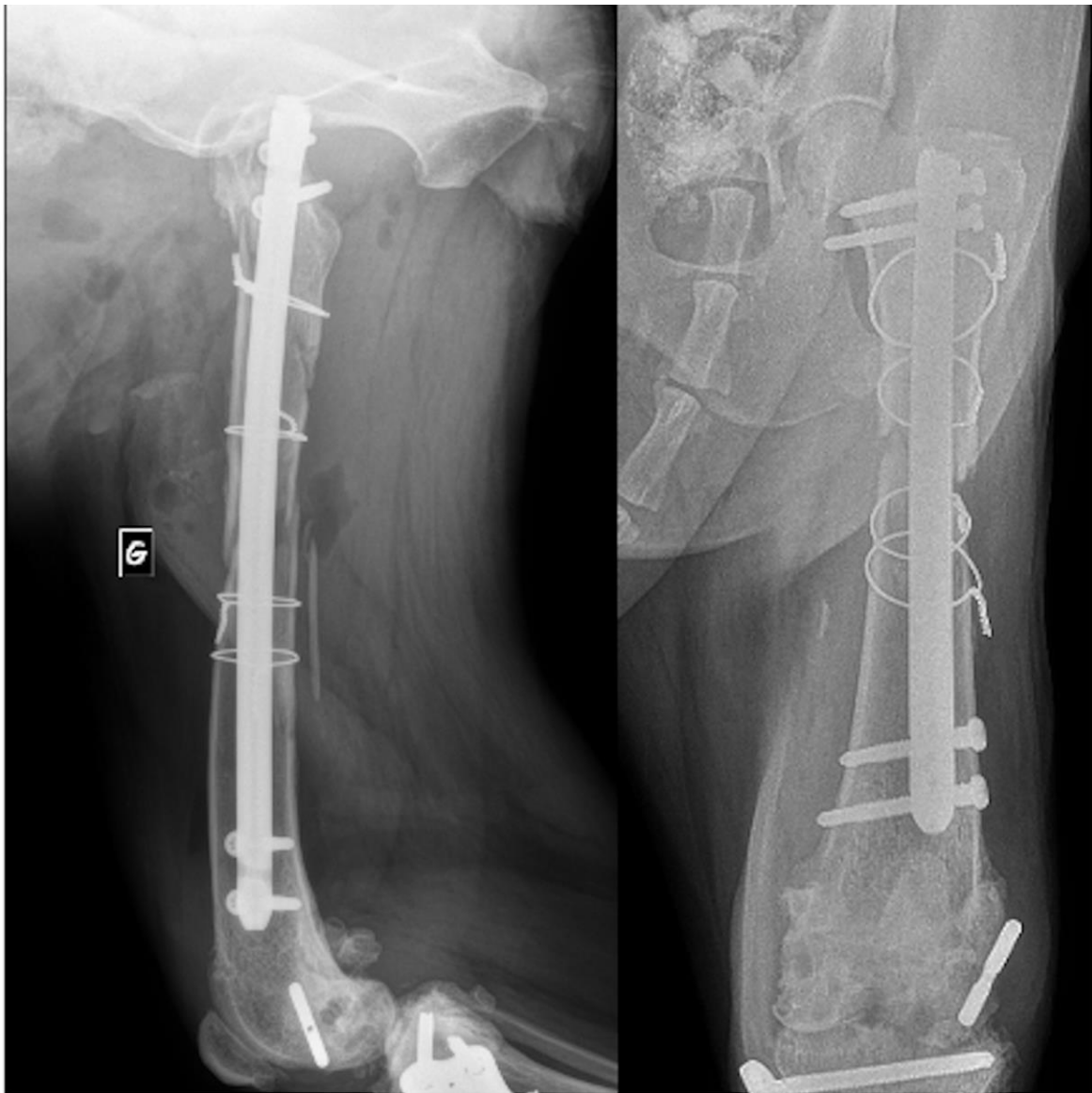

Immediate postoperative radiographs of the case in which a catastrophic complication occurred.