

Pathology in Practice

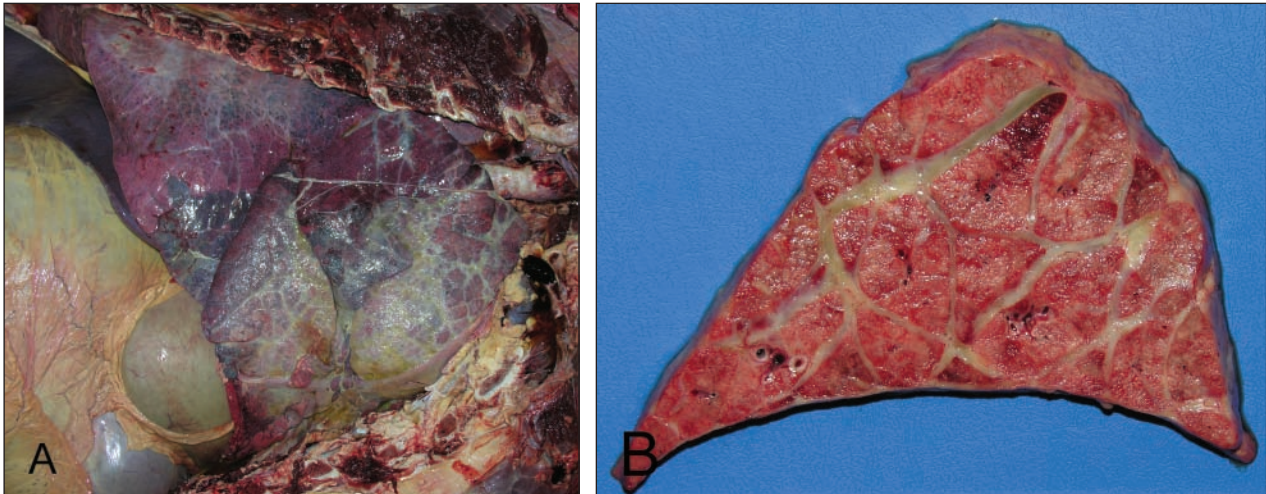

Figure 1—Photographs of the thoracic cavity (A) and the cut surface of the cranioventral portion of a lung (B) of a 3-year-old Hereford cow that died after a 24-hour period of recumbency and vocalization with labored breathing and nystagmus. In panel A, notice that the cranioventral lung area is red and consolidated and the pleural surface is coated with a thick layer of fibrin. The interlobular septa are prominent. On cut surface (panel B), the pulmonary parenchyma of the cranioventral area is diffusely firm; gray marbling and widening of interlobular septa by fibrin are apparent.

History

A 3-year-old Hereford cow was submitted for necropsy. The cow had a 24-hour history of recumbency and vocalization with labored breathing and nystagmus prior to death. Another cow on the farm reportedly had similar clinical signs and died within 48 hours after initial evaluation. Both cows had been obtained from a sale barn 7 days prior to death. The vaccination history of these cows was unknown.

Clinical and Gross Findings

On gross examination, the cow was in good body condition (body condition score, 4/9). Approximately

2 L of yellow serous fluid with strands of fibrin was present in the thoracic cavity. The lungs failed to collapse after the thoracic cavity was opened, and several fibrinous adhesions connected the visceral pleura to the parietal pleura. Bilaterally, the ventral portions of cranial lung lobes were firm and dark red and 2 necrotic foci were grossly visible. On cut surface, the consolidated lung parenchyma had a red and gray marbled appearance with widening of the interlobular septa (Figure 1) and the bronchial and bronchiolar lumens contained an exudate. The tracheal lumen contained moderate amounts of straw-colored foam, and there were disseminated petechiae throughout the tracheal mucosa. Multifocal petechiae were visible on the epicardium near the coronary groove. The bronchial lymph nodes were large, wet, and red on cut surface. Fresh lung tissue was submitted for bacterial culture and antimicrobial susceptibility testing, and fresh brain tissue was submitted for rabies virus fluorescent antibody testing.

Formulate differential diagnoses from the history, clinical and gross findings, and Figure 1—then turn the page →

This report was submitted by Sylvia H. Ferguson, BS; Raquel R. Rech, DVM, PhD, DACVP; and Elizabeth W. Howerth, DVM, PhD, DACVP; from the Department of Pathology, College of Veterinary Medicine, University of Georgia, Athens, GA 30602. Dr. Ferguson's present address is Veterinary Teaching Hospital, College of Veterinary Medicine, University of Tennessee, Knoxville, TN 37996. Dr. Rech's present address is Brazilian Agricultural Research Corporation (EMBRAPA), Centro Nacional de Pesquisa de Suínos e Aves, Caixa Postal 21, BR 153, km 110, Concordia, SC 89700-000, Brazil. Address correspondence to Dr. Howerth (howerth@uga.edu).

Histopathologic Findings

Samples of the lungs were sectioned and examined histologically. The architecture of the cranioventral areas of the lungs was obliterated by large areas of necrosis and inflammatory infiltrate centered on airways. Diffusely, the interlobular septa and pleura were markedly expanded by abundant fibrin and moderate numbers of degenerate and nondegenerate neutrophils (Figure 2). Bronchioles and alveoli were filled with eosinophilic cellular and karyorrhectic debris, abundant fibrin, edema, numerous necrotic leukocytes with streaming nuclei (oat cells), and macrophages (Figure 3). These areas contained colonies of gram-negative rods and intrabronchiolar gram-positive cocci. Multifocally, the blood and lymphatic vessels were distended and occluded by fibrin thrombi, and some of the vessels contained numerous colonies of gram-negative bacteria.

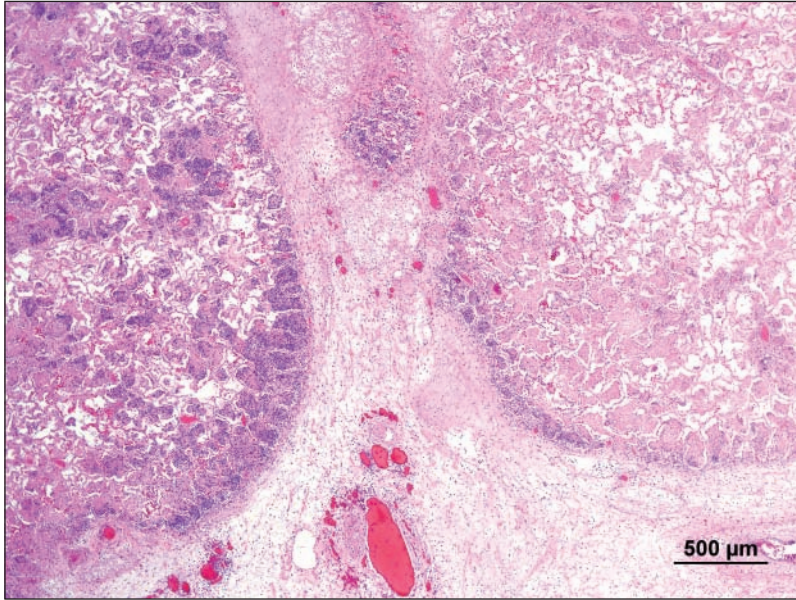

Figure 2—Photomicrograph of a section from the cranioventral portion of a lung from the cow in Figure 1. The normal lung architecture is obscured by inflammation and necrosis. Most alveoli are filled with large amounts of fibrin and necrotic leukocytes, and the interlobular septa are markedly expanded by abundant fibrin. H&E stain; bar = 500 μm .

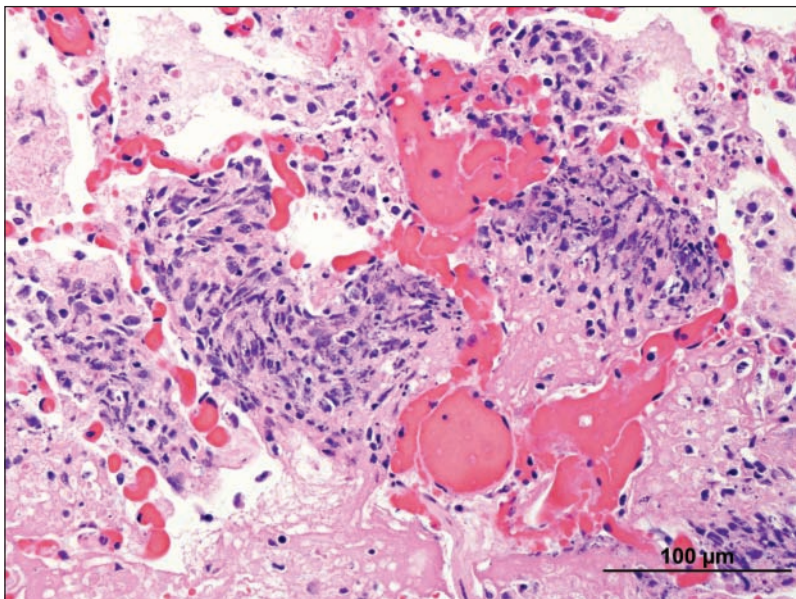

Figure 3—Photomicrograph of a section from the cranioventral portion of a lung from the cow in Figure 1. Necrotic leukocytes with nuclear streaming (also called oat cells) admixed with fibrin are present within alveoli. Oat cells are characteristic of *Mannheimia haemolytica* and *Histophilus somni* infections because of the production of leukotoxin by those organisms. H&E stain; bar = 100 μm .

Aerobic bacterial culture of lung tissue samples yielded heavy growth of *Mannheimia haemolytica* (consistent with the gram-negative rods detected histologically). The intrabronchiolar gram-positive cocci were considered likely secondary invaders. Results of antimicrobial susceptibility testing indicated that the *M haemolytica* was susceptible to amikacin, ceftiofur, florfenicol, gentamicin, trimethoprim-sulfamethoxazole, and tulathromycin but resistant to ampicillin and tetracycline. The fluorescent antibody testing of fresh brain tissue for rabies virus yielded negative results.

Morphologic Diagnosis

Severe, acute, multifocal, fibrinonecrotic, cranioventral lobar bronchopneumonia and pleuritis with gram-negative rods consistent with *M haemolytica* (bovine pneumonic manheimiosis [ie, shipping fever]).

Comments

The gross and histopathologic changes in the cow of this report were consistent with respiratory tract infection with *M haemolytica*. Respiratory tract disease in cattle is extremely common and is reported to cause 30% of all cattle deaths in the United States.^{1,2} Risk factors include crowding, mixing of naive animals, shipping, change in diet, castration, dehorning, and concurrent viral or bacterial infection.²⁻⁴ The most commonly proposed scenario for respiratory tract disease development in cattle involves exposure to a predisposing stress factor, which is followed by development of a primary respiratory viral infection that allows secondary infective bacteria to thrive.² Primary viral agents include infectious bovine rhinotracheitis virus, bovine respiratory syncytial virus, and parainfluenza 3 virus.^{2,3,5} In addition to *M haemolytica*, potential secondary infective bacteria include *Pasteurella multocida*, *Histophilus somni*, and *Mycoplasma bovis*.^{5,6}

Mannheimia haemolytica is the most commonly cultured bacterium associated with severe respiratory tract disease in feedlot cattle and has an important role in enzootic pneumonia in neonatal calves.^{2,3} Pneumonic manheimiosis is characterized by fever, tachypnea, labored breathing, signs of depression, and anorexia.² In animals with severe disease, signs of endotoxic shock, such as pale or dark mucous membranes, prolonged capillary refill time, and extremities that are cool to the touch, may be evident.^{1,2,7} Because infection with *Mannheimia* organisms devel-

ops via inhalation, lung lesions have a cranioventral distribution. This is primarily due to gravitational influences that lead to an increased deposition of inhaled particles within the ventral portions of the cranial lung lobes as well as an increased incidence of pooling of respiratory secretions that can trap bacteria.³ Grossly, infection with *M haemolytica* is characterized by fibrinopurulent pleuropneumonia and marbling of the lung tissue, with lobules that can be normal in color, gray, or red.^{3,5,6} Whole lobules can be hemorrhagic or undergo coagulation necrosis; interlobular septa are usually distended with fibrin-rich edema fluid, and interlobular lymphatic vessels may contain fibrin thrombi.^{3,5} Histologically, alveoli and interlobular septa are filled with large numbers of neutrophils and macrophages admixed with fibrin. The alveoli are often filled with necrotic leukocytes, termed oat cells, which have a streaming pattern of pale basophilic chromatin.^{3,5}

The differential diagnoses for fibrinous pleuropneumonia in cattle include infection with *H somni*, *P multocida*, and *Mycoplasma mycoides* small colony type; the latter is the etiologic agent of bovine contagious pleuropneumonia and an extremely important foreign animal disease of cattle.⁸ As in *M haemolytica* infection, oat cells are a characteristic feature of *H somni* pulmonary infections because both organisms produce a leukotoxin that causes pore formation within the leukocyte membrane, leading to lysis and necrosis.^{1,3,9} In cattle with *P multocida* infection, the cranioventral lobules are firm and dark red to purple and there is purulent exudate in the airways; fibrin on the pleura is not expected.² Bovine contagious pleuropneumonia and pneumonic manheimiosis are extremely difficult to distinguish grossly as well as histologically. However, grossly, *Mycoplasma* infections are associated with fibrinopleuropneumonia that is often unilateral and restricted to the caudal lung lobes.³ The effects of *M haemolytica* infection can be chronic; thus, such infections can substantially increase morbidity in a cattle population. Common sequelae of animals that survive fulminant pneumonic manheimiosis include chronic suppurative bronchopneumonia (which often allows colonization by secondary bacteria [eg, *Arcanobacterium pyogenes*]), pleural adhesions, pulmonary fibrosis, bronchiectasis, abscess formation, and pulmonary parenchymal sequestration. Sequestration is particularly debilitating because it is a permanent, nonfunctional nidus for infection.³

Mannheimia haemolytica is a gram-negative aerobic bacterium of the family Pasteurellaceae, formerly known as *Pasteurella haemolytica* biotype A, that normally resides in low numbers in the nasopharynx of cattle.³ As a commensal and opportunist microorganism, *M haemolytica* can only cause disease when the innate defense mechanisms in the lungs are diminished by high circulating concentrations of cortisol or concurrent infection.^{2,5,7} When these conditions are present, the function of the mucociliary apparatus and pulmonary alveolar macrophages is diminished and production of secreted antimicrobial proteins decreases; this allows for reduced clearance of *M haemolytica* from the lower airways and survival and overgrowth of the bacterium, leading to pneumonia.^{3,5,10}

Mannheimia haemolytica has many important virulence factors that contribute to its ability to induce acute respiratory tract disease. These virulence factors include leukotoxin (exotoxin), lipopolysaccharide, superoxide dismutase, iron-regulated outer membrane proteins, O-sialoglycoprotease, capsular polysaccharide, and neuraminidase.^{1,9,10} Leukotoxin, considered one of the most important virulence factors, binds specifically to CD18 on ruminant leukocytes and causes pore formation, thereby leading to cytolysis.⁶ As a result of neu-

trophil and macrophage lysis, the cell contents are released, which causes even more extensive pulmonary damage. To induce protective immunity against *M haemolytica*, vaccines must include several factors, such as leukotoxin, outer membrane proteins, capsular polysaccharide, and lipopolysaccharide.^{2,3,7,10} Lipopolysaccharides are an important virulence factor for any gram-negative bacterium and result in neutrophil and macrophage activation, production of proinflammatory cytokines (eg, tumor necrosis factor- α , interleukin-1 β , and interleukin-8), endothelial activation as well as widespread activation of the coagulation cascade, and eventual hypotensive shock.^{9,10} Lastly, iron-regulated outer membrane proteins are produced in response to iron depletion and allow for iron acquisition, which is necessary for the survival of *Mannheimia* organisms in vivo.¹ It is important to note that clinical disease is primarily caused by the host's response to the infection rather than secondarily caused by the release of toxins into the tissues. The host responds to *Mannheimia* infections via overwhelming infiltration of inflammatory cells and fibrin into the alveoli, which results in severe respiratory distress.³

Many antimicrobials, such as oxytetracycline, ceftiofur, spectinomycin, tilmicosin, and tulathromycin, are approved for treatment of pneumonic manheimiosis in cattle.^{2,7,11} A common herd practice is to treat metaphylactically (ie, treatment of some animals in a herd at high risk for active disease as others are being treated prophylactically) because > 60% of calves in US calf-cow operations are not vaccinated against bovine respiratory diseases prior to weaning.^{7,11} However, the best way to avoid *M haemolytica* infection is to precondition and properly vaccinate calves prior to feedlot sale.^{4,11} Appropriate management practices including preconditioning programs can be extremely beneficial to overall herd health by decreasing the incidence of bovine respiratory tract disease and its negative economic impact.⁴

References

1. Boyce JD, Lo RYC, Wilkie I, et al. *Pasteurella* and *Mannheimia*. In: Gyles CL, Prescott JF, Songer G, et al, eds. *Pathogenesis of bacterial infections in animals*. 3rd ed. Ames, Iowa: Blackwell Publishing, 2004;278–285.
2. Smith BP. Diseases of the respiratory system. In: *Large animal internal medicine*. 4th ed. St Louis: Mosby Elsevier, 2009;602–624.
3. Caswell JL, Williams KJ. Respiratory system. In: Maxie MG, ed. *Jubb, Kennedy, and Palmer's pathology of domestic animals*. Vol 2. 5th ed. Edinburgh: Saunders Elsevier, 2007;604.
4. Step DL, Krehbiel CR, DePra HA, et al. Effects of commingling beef calves from different sources and weaning protocols during forty-two day receiving period on performance and bovine respiratory disease. *J Anim Sci* 2008;86:3146–3158.
5. McGavin MD, Zachary JF. Respiratory system. In: *Pathologic basis of veterinary disease*. 4th ed. St Louis: Mosby Elsevier, 2007;466–524.
6. Confer AW. Update on bacterial pathogenesis in BRD. *Anim Health Res Rev* 2009;10:145–148.
7. Rice JA, Carrasco-Medin L, Hodgkin DC, et al. *Mannheimia haemolytica* and bovine respiratory disease. *Anim Health Res Rev* 2008;8:117–128.
8. Schneider HP, van der Lugt JJ, Hübschule OJB. Contagious bovine pleuropneumonia. In: Coetzer JAW, Tustin RC, eds. *Infectious diseases of livestock*. Vol 2. Cape Town, South Africa: Oxford University Press Southern Africa, 2004;2047–2057.
9. Jeyaseelan S, Sreevatsan S, Maheswaran SK. Role of *Mannheimia haemolytica* leukotoxin in the pathogenesis of bovine pneumonia pasteurellosis. *Anim Health Res Rev* 2002;3:69–82.
10. Ackermann MR, Brogden KA. Response of the ruminant respiratory tract to *Mannheimia* (*Pasteurella*) *haemolytica*. *Microbes Infect* 2000;2:1079–1088.
11. Step DL, Engelken T, Romano C, et al. Evaluation of three antimicrobial regimens used as metaphylaxis in stocker calves at high risk of developing bovine respiratory disease. *Vet Ther* 2007;8:136–147.